Review Article

Nerve Transfers for the Upper Extremity: New Horizons in Nerve Reconstruction

Abstract

Nerve transfers are key components of the surgeon's armamentarium in brachial plexus and complex nerve reconstruction. Advantages of nerve transfers are that nerve regeneration distances are shortened, pure motor or sensory nerve fascicles can be selected as donors, and nerve grafts are generally not required. Similar to the principle of tendon transfers, expendable donor nerves are transferred to denervated nerves with the goal of functional recovery. Transfers may be subdivided into intraplexal, extraplexal, and distal types; each has a unique role in the reconstructive process. A thorough diagnostic workup and intraoperative assessment help guide the surgeon in their use. Nerve transfers have made a positive impact on the outcomes of nerve surgery and are essential tools in complex nerve reconstruction.

Although not a new concept, nerve transfers have become an increasingly important technique in the strategic algorithm for nerve reconstruction. Pioneers such as Flouren introduced the rooster plexus model in 1820, Balance described the spinal accessory nerve (SAN) transfer to the facial nerve in 1903, Vulpius described use of the medial pectoral nerve in 1920, and Seddon, the transfer of intercostal nerves (ICNs) in 1963.¹

The definition of nerve transfer is the surgical coaptation of a healthy nerve donor to a denervated nerve. The principle is similar to that of tendon transfers in that a necessary distal function is recovered by sacrificing another function that is less essential to the patient. Synonyms for nerve transfer are nerve-to-nerve neurotization, heterotopic nerve suture, and nerve crossing. The term neurotization should be reserved to describe the direct implantation of a divided donor nerve into muscle, which has shown promise in an animal model.^{1,2}

Indications and Contraindications

A variety of indications exists for nerve transfer, primarily when the proximal nerve end is nonfunctional or nerve reconstruction would require an excessively long nerve graft. Nerve transfer may expedite reinnervation when traditional nerve grafting would exceed the expected viability of motor end plates and muscle (approximately 12 to 18 months).³ Nerve transfer may also be indicated in patients in whom the zone of injury is very broad, with dense scarring. Nerve transfer outside the zone of injury is more surgically efficient

Steve K. Lee, MD Scott W. Wolfe, MD

From the Hospital for Special Surgery and Weill Cornell Medical College, New York, NY.

Dr. Lee or an immediate family member has received royalties from, is a member of a speakers' bureau or has made paid presentations on behalf of, and serves as a paid consultant to or is an employee of Arthrex; serves as an unpaid consultant to Synthes; has received research or institutional support from Arthrex, DePuv Mitek, Integra LifeSciences, Medartis, Axogen, and Checkpoint; and serves as a board member, owner, officer, or committee member of the American Society for Surgery of the Hand. Dr. Wolfe or an immediate family member has received royalties from Extremity Medical; is a member of a speakers' bureau or has made paid presentations on behalf of Small Bone Innovations and TriMed; serves as a paid consultant to or is an employee of Extremity Medical and Small Bone Orthopedics; and serves as a board member, owner, officer, or committee member of the New York Society for Surgery of the Hand.

J Am Acad Orthop Surg 2012;20: 506-517

http://dx.doi.org/10.5435/ JAAOS-20-08-506

Copyright 2012 by the American Academy of Orthopaedic Surgeons.

and outcomes, more predictable.⁴

In the upper extremity, nerve transfer is most commonly used for reconstruction of brachial plexus injury. Other indications include complex injuries to peripheral nerves, especially when associated with fractures and dislocations, lacerations, injuries from projectiles, neoplasia, or, occasionally, neuralgic amyotrophy (Parsonage-Turner syndrome).

Contraindications for nerve transfer include the presence of a superior reconstructive option, excessive time between injury and reinnervation (ie, >18 months), or donor nerve motor strength of less than Medical Research Council grade M4.

Advantages of Nerve Transfer

Nerve transfer has the distinct advantage over primary nerve repair and long nerve grafting of shortening the length that the nerve must regenerate by bringing the donor nerve closer to the target organ.3,5 With nerve transfer, pure motor fascicles with maximal axonal counts are directed to a recipient nerve. Optimally, nerves are directly transferred to the recipient nerve without an interposed nerve graft. As opposed to tendon transfer, when nerve transfer is successful, recovered function is similar to the original muscle function because synchronous physiologic motion may be achieved. With quicker nerve recovery, more rapid motor reeducation is also possible.

Nomenclature

Intraplexal versus extraplexal: Intraplexal refers to nerve transfers in which the donor nerve originates in the brachial plexus, including the terminal peripheral nerve branches above the elbow. Examples include the medial pectoral or thoracodorsal nerve to the axillary nerve, a fascicle of the ulnar nerve to the biceps motor branch, a fascicle of the median nerve to the brachialis motor branch, and triceps branches of the radial nerve to the axillary nerve and its branches. Extraplexal refers to donor nerves that originate outside the plexus. Examples include the SAN to the suprascapular nerve (SSN) and the ICN or phrenic nerve to the musculocutaneous nerve (MCN).

Distal transfer: Nerve transfer that is at or distal to the elbow.

Single versus dual transfer: Single transfer refers to the use of one nerve transfer to achieve one action. An example of a single transfer is an ulnar nerve fascicle to the biceps motor branch to achieve elbow flexion. Dual transfer refers to the use of two nerve transfers to achieve one action. An example is an ulnar nerve fascicle to the biceps motor branch and a median nerve fascicle to the brachialis motor branch to achieve elbow flexion.

Direct nerve transfer: A direct nerve transfer connects the donor nerve to the recipient nerve without an interposed graft. If a tensionless nerve coaptation is not possible, an interposition nerve graft must be used.

Motor versus sensory transfer: Transfers with the goal of recovering motor or sensory function. Transfers performed to restore sensory function have the added benefit of decreasing neuropathic pain.⁶

End-to-end, end-to-side, reverse endto-side: End-to-end nerve transfer refers to direct coaptation of the end of the donor nerve to the proximal end of the recipient nerve (Figure 1). End-to-side nerve transfer describes coaptation of the proximal end of the recipient nerve to an epineural window in the side of an intact and functioning donor nerve. Reverse end-to-side is when the end of a freshly divided donor nerve is coapted to an epineural window in the side of an intact but functionally compromised recipient nerve.⁷ End-toend transfer is preferable for all transfers; reverse end-to-side transfers have not been demonstrated to improve motor outcomes in humans but do show experimental promise.^{7,8} End-to-side transfers have demonstrated efficacy in sensory nerves.^{3,6}

The most common upper extremity deficits that benefit from nerve transfer are elbow flexion and shoulder stabilization, abduction, and external rotation. Other indications include scapular stabilization for winging, elbow extension, wrist extension, finger and thumb extension, finger flexion, and intrinsic hand function. Tables 1 to 3 describe intraplexal, extraplexal, and distal motor transfers. Sensory deficits of the thumb, index, ring and small finger and ulnar border of the hand are treated by nerve transfers listed in Table 4.

Intraplexal donors include the following: ulnar nerve fascicle, median nerve fascicle, medial pectoral nerve, thoracodorsal nerve, triceps branches of the radial nerve, brachialis branch of the MCN, and pectoral fascicle from the middle trunk of C7.

Extraplexal donors include the following: SAN, ICNs, phrenic nerve, and contralateral C7 nerve root.

Distal transfer donors include the following: distal anterior interosseous nerve (AIN), radial nerve branch to the extensor carpi radialis brevis, supinator branches of the posterior interosseous nerve (PIN), and radial nerve branch to the brachioradialis.

Common Transfers and Outcomes

Intraplexal Transfers

Ulnar Nerve Fascicle to Biceps Motor Branch

Transfer of the ulnar nerve fascicle to the biceps motor branch, described by Oberlin et al⁹ in 1994, critically altered the approach to modern

Nerve Transfers for the Upper Extremity: New Horizons in Nerve Reconstruction

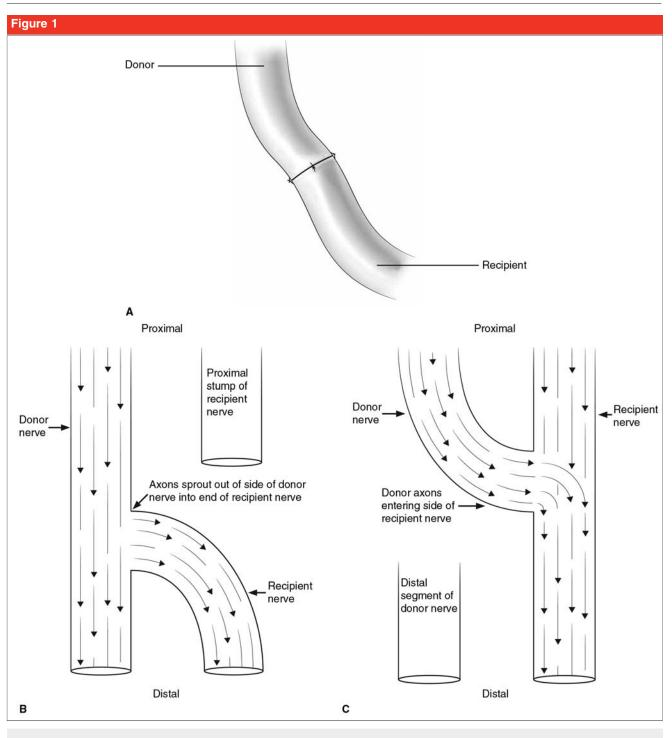

Illustrations of the types of nerve transfer. A, End-to-end. B, End-to-side. C, Reverse end-to-side.

nerve transfers. In this transfer, one or two fascicles of the ulnar nerve are transferred directly to the motor branch of the biceps. In our practice, fascicles are identified intraoperatively by electrically stimulating an individual fascicle (Checkpoint Surgical Stimulator; Checkpoint Surgical, Cleveland, OH) and observing the distal muscular contraction. A fascicle to the flexor carpi ulnaris is chosen, which is usually in the lateral or central part of the nerve;¹⁰ any fascicles that give no response are presumed to be sensory, and those that cause flexor digitorum profundus stimulation are avoided. Evidence suggests that any of the fasci-

Table 1

Common Intraplexal Motor	Transfers		
Motor Deficit	Recipient Nerve or Nerves	Donor Nerve or Nerves	Comment
Elbow flexion	Musculocutaneous nerve: bi- ceps and brachialis branches dual transfer	Ulnar nerve fascicle and me- dian nerve fascicle	Primary choice, if possible, in upper nerve root brachial plexus injury (C5-6, C5-7)
	Musculocutaneous nerve	Medial pectoral nerve	Secondary choice
	Musculocutaneous nerve	Thoracodorsal nerve	Secondary choice
Shoulder stabilization/abduction/ external rotation	Suprascapular nerve and axil- lary nerve dual transfer	Spinal accessory nerve and triceps branches	Primary choice, if possible, com- bination intraplexal and extra- plexal
Shoulder stabilization/abduction	Axillary nerve	Medial pectoral nerve	Secondary choice
	Axillary nerve	Thoracodorsal nerve	Secondary choice
Scapular stabilization/anti- winging	Long thoracic nerve	Thoracodorsal nerve	Primary choice if possible
	Long thoracic nerve	Pectoral fascicle from middle trunk from C7	Secondary choice
Thumb and index finger flexion	Posterior fascicle of the median nerve in the arm which corre- sponds to the anterior in- terosseous nerve	Brachialis branch of musculo- cutaneous nerve or extensor carpi radialis brevis supinator branches of radial nerve	For lower trunk plexus injury or high median nerve injury. Cou- pled with tenodesis of the four flexor digitorum profundus ten- dons in the forearm
Elbow extension	Triceps branch of radial nerve	Ulnar nerve fascicle to flexor carpi ulnaris or median nerve fascicle to flexor digitorum superficialis	-

Table 2

Common Extraplexal Motor Transfers Motor Deficit Recipient Nerve or Nerves Donor Nerve or Nerves Comment Elbow flexion Intercostal nerves Primary choice if intraplexal Musculocutaneous nerve nerve transfers not possible Musculocutaneous nerve Spinal accessory nerve Secondary choice Musculocutaneous nerve Phrenic nerve Infrequently performed given decreased exercise tolerance Shoulder stabilization/abduction/ Suprascapular nerve Spinal accessory nerve Primary choice as part of dual external rotation nerve transfer with triceps branches to axillary nerve Suprascapular nerve Intercostal nerves Secondary choice Shoulder stabilization/abduction Axillary nerve Intercostal nerves Secondary choice if triceps branch is not available Scapular stabilization/anti-Intercostal nerves Secondary choice if thoracodor-Long thoracic nerve winging sal nerve is not available Intercostal nerves Elbow extension Triceps branch of radial nerve Musculocutaneous nerve, me-Elbow flexion, hand function Contralateral C7 For five-root avulsion in a young dian nerve patient, less commonly performed

cles of the ulnar nerve at the level of the proximal arm can be used for transfer without the loss of ulnar nerve function.¹¹ After 10 years of experience, Teboul et al¹² reported their outcomes in 32 patients with upper nerve root brachial plexus injuries (C5-6, C5-7). There were no deficits in the donor ulnar nerve; 24 of 32 patients achieved strength grade M3 or higher. A Steindler flexorplasty

	L ()

Common Distal Motor Transfers

Motor Deficit	Recipient Nerve or Nerves	Donor Nerve or Nerves	Comments
Intrinsic hand	Ulnar nerve motor branch	Distal anterior interosseous nerve	For high ulnar nerve lesions
Thumb, finger extension	Posterior interosseous nerve branches of radial nerve	Nerve to supinator	For C7-T1 plexus injuries
Wrist, finger extension	Radial nerve branch to exten- sor carpi radialis brevis and posterior interosseous nerve	Median nerve fascicles to flexor digitorum superficialis and median nerve fascicles to flexor carpi radialis	Dual transfer
Thumb, finger flexion	Anterior interosseous nerve	Radial nerve branch to the brachioradialis	Indicated for lower trunk plexu injury or high median nerve injury. Coupled with tenodes of the four flexor digitorum profundus tendons in the for arm

Table 4

Sensibility Deficit	Recipient Nerve or Nerves	Donor Nerve or Nerves	Comments
Radial hand	Lateral cord contribution to the median nerve	Intercostal sensory nerve branches	Proximal transfer
Thumb and index finger	Common digital nerve to first web space, radial digital nerve to thumb	Superficial radial nerve	-
	Digital nerves of the ulnar as- pect of the thumb and radial aspect of the index finger	Digital branches of superficial radial nerve	Very distal transfer
	Common digital nerve to first web space, radial digital nerve to thumb	Common digital nerve to third web space	-
	Common digital nerve to first web space, radial digital nerve to thumb	Common digital nerve to fourth web space	-
	Common digital nerve to first web space, radial digital nerve to thumb	Dorsal branch of the ulnar nerve	_
Ring and small fingers	Ulnar nerve	Lateral antebrachial cutaneous nerve	C7-T1 injuries
	Common digital nerve to fourth web space, ulnar digital nerve to small finger	Common digital nerve to third web space	_
Ulnar border of hand	Dorsal branch of the ulnar nerve	Lateral antebrachial cutaneous nerve	_
	Dorsal branch of the ulnar nerve	Median nerve at distal forearm (end to side)	—

was performed as a secondary procedure in 10 patients with strength grade M3 or lower. Overall, including all patients with and without Steindler flexorplasty, 30 of 32 patients achieved a good (M4) or a fair (M3) result. Leechavengvongs and colleagues reported 30 of 32 patients with M4 strength¹³ and, in a different series, 13 of 15 patients with M4 strength, without using the complementary Steindler flexorplasty.^{13,14}

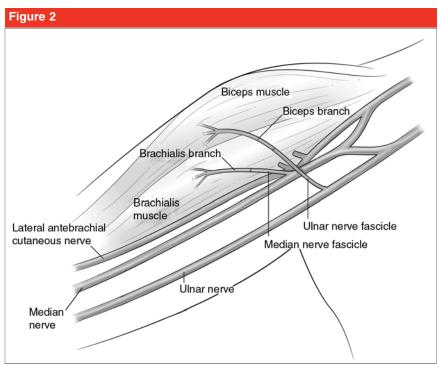

fers. However, these authors still use the dual nerve transfer in practice. Garg et al⁴ performed a systematic review comparing the outcomes of nerve transfers for elbow function with autogenous nerve grafting from C5 or C6; they found that 83% of nerve transfers achieved elbow flexion strength of grade M4 or higher, and that 96% achieved grade M3 or higher. By comparison, for nerve graft outcomes, 56% achieved grade M4 or higher and 82% achieved grade M3 or higher. The authors concluded that, compared with traditional nerve grafting for restoration of elbow function, nerve transfers led to improved outcomes.⁴

Triceps Branch to Axillary Nerve

Illustration of dual transfer to regain elbow flexion. Transfer of an ulnar nerve fascicle to the biceps motor branch, plus transfer of a median nerve fascicle to the brachialis motor branch.

Medial Pectoral or Thoracodorsal Nerve to Musculocutaneous Nerve

Brandt and Mackinnon¹⁵ reported on five cases in which biceps/brachialis reinnervation was performed by using one or more medial pectoral nerve branches, which lie in close proximity to the MCN. Novak et al¹⁶ examined the feasibility and success of the thoracodorsal transfer to the MCN; in five of six cases, the patients recovered M4 or M5 strength of elbow flexion.

Dual Transfer: Ulnar Nerve Fascicle to Biceps Transfer and Median Nerve Fascicle to Brachialis

Given the initial 80% success rate with the single nerve transfer for elbow flexion, Ray et al,¹⁰ Mackinnon et al,¹⁷ and Liverneaux et al¹⁸ proposed a dual transfer to regain elbow flexion. The first part of the dual transfer is transfer of an ulnar nerve fascicle to the biceps motor branch, as described above. This is followed by transfer of a median nerve fascicle (generally, the branch to the flexor carpi radialis or flexor digitorum superficialis) to the brachialis motor branch (Figure 2). In practice, either ulnar or median nerve fascicles may be transferred to either the biceps or brachialis branches, depending on the patient's anatomy. Liverneaux et al¹⁸ reported on 10 patients, all with grade M4 elbow flexion strength. Ray et al¹⁰ reported on 29 patients: 23 had strength of grade 4 or better, and 4 had grade 3. There were no donor deficits.

Mackinnon et al¹⁷ and Liverneaux et al¹⁸ make a strong argument for dual transfer for elbow flexion, especially compared with previous published results of single transfer. Carlsen et al¹⁹ reported that, with the numbers tested, there was no difference between single and dual trans-

Regarding shoulder function, a key transfer is the triceps branch of the radial nerve to the axillary nerve.^{20,21} The nerve branches to the long, medial, or lateral head of the triceps are transferred to branches of the axillary nerve. Because of the critical importance of external rotation, Bertelli and Ghizoni²¹ recommend transfer to both the anterior branch and the teres minor branch. Transfer of the triceps branch to the axillary nerve may be combined with SSN reinnervation,^{21,22} thereby making the procedure a dual nerve transfer for both shoulder abduction and external rotation (Figure 3). In seven patients who had dual transfers of SAN to SSN and of the triceps branch to the axillary nerve, Leechavengyongs et al²⁰ reported all patients as having grade M4 deltoid function with 124° of abduction. In 10 patients with C5-6 brachial plexus injury, Bertelli and Ghizoni²¹ reported that, with dual shoulder nerve transfers, 3 patients had grade M4 abduction, 7 had grade M3 shoulder abduction (average, 92°), 2 had grade M4 external rotation, and 5 had grade M3 external rotation; average external rotation was 93° from full internal rotation. In their systematic re-

Nerve Transfers for the Upper Extremity: New Horizons in Nerve Reconstruction

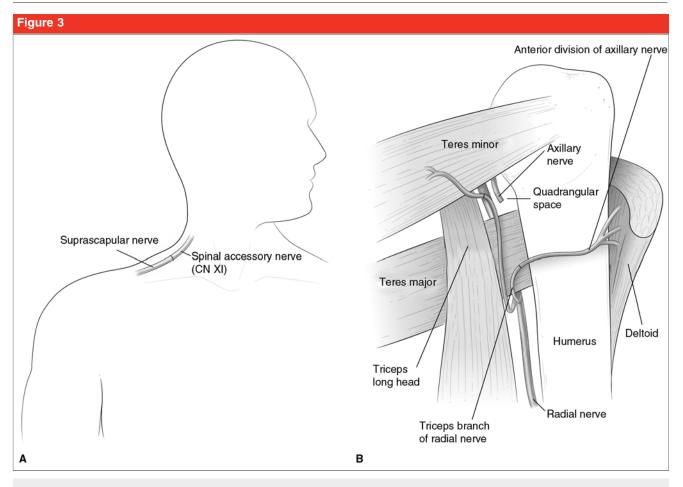

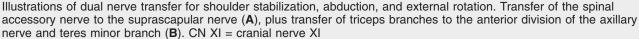

view, Garg et al⁴ found that 74% of patients with dual nerve transfers had shoulder abduction strength of grade M4 or higher, compared with 35% of patients with single nerve transfer and 46% of patients with nerve grafts. They concluded that dual nerve transfers are associated with improved outcomes for shoulder abduction.

Thoracodorsal Nerve to Long Thoracic Nerve

Raksakulkiat et al²³ have shown the feasibility and value of reinnervating the serratus anterior muscle using the thoracodorsal nerve in five patients with C5-6 root avulsion. Postopera-

tively, two patients had no scapular winging, and three had decreased scapular winging. These patients also had transfers of the SAN to SSN and of the triceps branch to the axillary nerve. Average shoulder external rotation from the fully internally rotated resting position improved to 124°. The authors concluded that reinnervating the serratus anterior muscle is beneficial for shoulder function.²⁴ This finding may be particularly important in managing patients with C5-7 injuries and consequent complete denervation of the serratus anterior; reinnervation should be considered critical to restoration of shoulder function.

Extraplexal Transfers

Spinal Accessory Nerve to Suprascapular Nerve

The SAN (ie, cranial nerve XI) innervates the sternocleidomastoid and trapezius muscles. Transferring the distal fascicles of the SAN to the SSN is part of a key nerve transfer set for regaining shoulder function. In this transfer, the inferior branch of the SAN is divided distally and directly transferred to the SSN. Superior branches to the trapezius are left intact, which preserves strong trapezius function. It is best to transfer without a nerve graft; interposed nerve grafting worsens results.^{22,25}

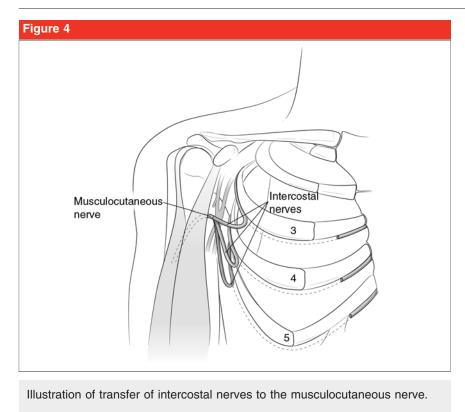

Segmental injury of the SSN can occur; patients with upper trunk or C5 root injuries can also have a distal injury to the SSN at the suprascapular notch, especially those who have sustained scapular fractures, scapulothoracic dissociation, and clavicle dislocations. In these situations, Bertelli and Ghizoni²⁶ proposed to dissect both the SAN and SSN via a distal oblique supraclavicular incision, prolonged up to the scapular notch, so that the SSN can be decompressed and the nerve inspected for continuity. As discussed, dual transfers for shoulder function lead to improved results over isolated transfers to the axillary nerve.^{4,22,25,26} However, poor recovery of external rotation continues to affect outcomes, especially with more extensive injury patterns. Bertelli and Ghizoni²⁶ showed that no patient with a five-level plexus palsy recovered external rotation. Suzuki et al²⁷ reported results in 12 patients with a mix of injuries at the C5-6, C5-7,

and C5-8 levels, with mean outcomes of 77° abduction and 17° external rotation. With less severe, isolated C5-6 injury, patients have better results.²¹

Intercostal Nerve

ICNs are among the most useful and dependable extraplexal donors. Used most frequently in cases of five-level (C5-T1) plexus palsy, up to seven ICNs can be transferred to regain some control of the upper extremity. ICNs are most frequently used for restoration of elbow flexion, but other recipients include the axillary nerve, long thoracic nerve, and SSN (Figure 4). A systematic review by Merrell et al²² showed that 72% of patients achieved elbow flexion recovery of grade M3 or better when direct transfer of ICNs to MCNs was performed; only 47% achieved grade M3 or better when interposed nerve grafts were used. Given the original function of the ICNs, it is not considered a synergistic transfer; retrain-

ing takes dedicated patient effort and considerable time (12 to 24 months). The sensory branches of the ICNs may also be used for recovery of limited hand sensation and relief of neuropathic pain.²⁸ Kovachevich et al²⁹ reported a 15% complication rate with ICN transfers, the most common being pleural tears. They stated that the current literature shows minimal effect of ICN harvest on pulmonary function. Giddins et al³⁰ reported no pulmonary dysfunction after intercostal harvest, even with concomitant phrenic nerve palsy. ICNs may also be used as the motor nerve for free-functioning muscle transfers.31

Phrenic Nerve to Musculocutaneous Nerve

The phrenic nerve is most commonly used as a donor to regain elbow flexion when other donor nerves are not available. Exposure of the phrenic nerve is rapid, but it must be lengthened by a nerve graft to reach the MCN or the median nerve. Endoscopic harvest has been described to lengthen the donor phrenic nerve to allow for direct transfer to the MCN or median nerve.³² Gu and Ma³³ reported on results of this technique in 65 patients; 85% achieved a strength grade of M3 or higher, and 50% achieved a grade of M4 or M5. Pulmonary function tests showed decreased pulmonary capacities within 1 year of surgery, improving toward 2 years. Disadvantages of this transfer are that, in young, active patients, the donor defect may permanently affect aerobic performance. Also, considerable retraining is required. Because of this, the phrenic nerve transfer has diminished in popularity in the last several years.

Contralateral C7

The contralateral C7 nerve root or its posterior division may be prolonged with a nerve graft and

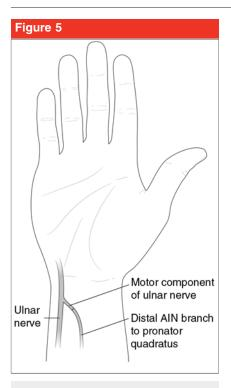

Illustration of transfer of the distal anterior interosseous nerve (AIN) to the ulnar motor nerve.

crossed over the chest to the injured side, to be used as a donor nerve when there is a paucity of other nerve donors. The best results have been reported in young patients with complete five-level (C5-T1) root avulsions. In this transfer, the ipsilateral full-length vascularized ulnar nerve graft is raised on a pedicle based on the superior ulnar collateral artery and is reversed to cross the chest to the contralateral brachial plexus. Usually several fascicles of C7 are isolated, identified as fascicles to the shoulder, then divided and coapted to the ulnar nerve. Usual targets include the median nerve and/or the MCN. Hierner and Berger³⁴ reported on 10 cases-6 to the MCN, 4 to the median nerve. All 10 patients had temporary donor sensory deficits but no donor motor deficits. All six of the MCN transfer patients had M3 or M4 elbow flexion return, but two required a "start" command-that is, contracting the contralateral latissimus dorsi muscle to flex the elbow. These authors reported no functional median nerve recovery in the four median nerve patients.

Liu et al³⁵ reported on two cases with severe donor C7 motor and sensory deficits. Full functional recovery was documented at 6 months. However, objective qualitative and quantitative differences in the motor and sensory deficits in the donor limbs were still present at 1.5 to 2 years. Songcharoen et al³⁶ reported on 21 patients with transfer of the contralateral C7 to the median nerve; 6 patients (29%) obtained grade M3 recovery of the wrist and finger flexors, and 4 (19%) achieved grade M2. Ten of the 21 patients (48%) achieved British Medical Research Council grade S3, and 7 (33%) had grade S2 recovery in the median nerve distribution. Average time to recovery was 34 months. Three of 6 patients aged <18 years had grade M3 finger flexion; 3% of the original 111 patient cohort had motor deficits in the donor extremity, with permanent wrist extension weakness in one patient. Sammer at al³⁷ recommended against the use of this procedure, given its poor outcomes and risk of permanent donor site morbidity. Enthusiasm for this transfer has waned in recent years.

Distal Transfers

Brachialis Motor Branch to the Anterior Interosseous Nerve, Coupled With Tenodesis of

the Flexor Digitorum Profundus For patients with the rare C8-T1 or lower trunk plexus injury, and potentially for patients with a high median nerve injury, the brachialis motor branch of the MCN can be transferred to the posterior third of the median nerve in the arm to restore median motor function.^{3,38} The posterior third of the median nerve was identified by Zheng et al³⁸ to represent the AIN fascicles. This transfer must be coupled with sideto-side flexor digitorum profundus tenodesis to transmit forces from the median-innervated index and middle fingers to the ulnar-innervated ring and small fingers. Zheng et al³⁸ reported that five of six patients had recovery of digital flexion at 18month follow-up. Grip strength averaged 66 lb.

Distal Anterior Interosseous Nerve to Ulnar Nerve Motor Branch

For patients with high ulnar nerve lesions, the AIN branch to the pronator quadratus can be transferred to the motor branch of the ulnar nerve^{39,40} (Figure 5). In a series of eight patients, all had reinnervation of their intrinsic muscles at 18 months. Pinch increased from 2.2 lb preoperatively to 13.8 lb postoperatively. Grip strength increased from 8.8 lb to 61.2 lb.³⁹

Supinator Branches to Posterior Interosseous Nerve

In the uncommon C7-T1 palsies of the brachial plexus, shoulder and elbow function is preserved, but digital function is absent. Supinator muscle function is preserved because innervation arises from the C6 nerve root. Sacrifice of the supinator motor branches does not eliminate supination because biceps muscle function is preserved in C7-T1 palsies. Bertelli et al⁴¹ performed a cadaver feasibility study and showed that one or two branches of the PIN to the supinator can be transferred to the PIN branches that innervate the extensor pollicis longus and the extensor digitorum communis muscles (Figure 6). These authors later reported that four of four patients had full metacarpophalangeal joint extension after this transfer.⁴² Dong et al⁴³ also reported good results with this transfer.

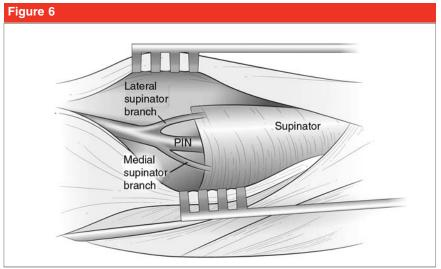

Illustration of transfer of supinator branches to the posterior interosseous nerve (PIN). (Adapted with permission from Bertelli JA, Ghizoni MF: Transfer of supinator motor branches to the posterior interosseous nerve in C7-T1 brachial plexus palsy. *J Neurosurg* 2010;113[1]:129-132.)

Median Nerve Branches to Radial Nerve Branches

This procedure is a dual transfer set in which median nerve branches to the flexor digitorum superficialis are transferred to the radial nerve branch to the extensor carpi radialis brevis, and median nerve branches to the flexor carpi radialis are transferred to the PIN.44,45 Ray and Mackinnon⁴⁶ reported that 18 of 19 patients had good to excellent wrist extension; 9 patients also had pronator teres to extensor carpi radialis brevis tendon transfer. Twelve of 19 patients had good to excellent finger and thumb extension (grade M4 or M4+), 2 of 19 had fair recovery (M3), and 5 of 19 had poor recovery (M0 to M2) (Figure 7). A comparative functional study of nerve transfers versus tendon transfers for restoration of PIN function has not been performed.

Sensory Transfers

Sensory transfers are employed to regain essential zones of sensibility and to decrease neuropathic pain.⁶ Bertelli and Ghizoni⁴⁷ reported on very

August 2012, Vol 20, No 8

distal superficial radial nerve transfers to the digital nerves of the ulnar aspect of the thumb and radial aspect of the index finger in eight patients with high median nerve lesions. Protective or better sensation was recovered in all patients. Ducic et al⁴⁸ presented two successful cases of radial sensory nerve transfers to the thumb and index finger. In C7-T1 injuries, the lateral antebrachial cutaneous nerve can be transferred to the ulnar nerve in the arm to regain distal sensory function.

Authors' Preferred Nerve Transfers and Reconstructive Strategies

Nerve transfers are part of our armamentarium for nerve reconstruction, along with nerve grafting and secondary procedures. When we evaluate a patient with brachial plexus injury, the physical examination, imaging studies, and electrodiagnostic studies help us define whether viable roots are present to use for reinnervation. We routinely employ

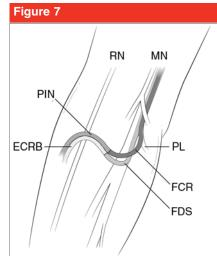

Illustration of transfer of median nerve branches to the posterior interosseous nerve (PIN) and extensor carpi radialis brevis (ECRB) branches. FCR = flexor carpi radialis, FDS = flexor digitorum superficialis, MN = median nerve, PL = palmaris longus, RN = radial nerve. (Adapted with permission from Ray WZ, Mackinnon SE: Clinical outcomes following median to radial nerve transfers. *J Hand Surg Am* 2011;36[2]:201-208.)

intraoperative electrodiagnostic studies and histopathologic frozen-tissue examination to further evaluate potential donor root viability. Each reconstructive strategy is individualized.

Our main goals for reinnervation are (1) elbow flexion, (2) shoulder abduction and external rotation, (3) scapular stabilization, (4) elbow extension, (5) sensory reinnervation for control of neuropathic pain, and (6) restoration of distal (below-elbow) function. For elbow flexion, we prefer the double fascicular transfer of ulnar and median fascicles to biceps and brachialis. We perform double nerve transfers whenever possible for shoulder recovery-generally, transfer of the SAN to the SSN and of the triceps, medial pectoral, thoracodorsal, or ICN to the axillary nerve. Whenever possible, reinnervation of the teres minor branch of the axillary nerve is performed to improve external rotation. If there is an intact C5 nerve root, the target will often be the axillary nerve or the posterior cord, lengthened by sural nerve grafts.

ICNs are our extraplexal source of choice, especially in five-level plexus injuries. Common intercostal targets are the MCN, axillary nerve, and long thoracic nerve. Intercostal sensory nerves are often transferred to the lateral cord contribution of the median nerve for pain relief and protective sensibility. "Crossing the elbow" for hand and wrist reanimation with nerve reconstruction is relatively ineffective in adult total plexus palsies; if there is insufficient nerve regeneration 2 years after nerve reconstruction, we generally employ a combination of tendon transfers, joint fusions, and freefunctioning muscle transfers to improve the position and function of the wrist and hand. The phrenic nerve and contralateral C7 are not common donor sources in our practice.

Summary

Nerve transfers are a vital part of the global strategy for the surgical treatment of brachial plexus and complex nerve injuries. All of the various types of transfers may be used for a variety of indications, including intraplexal, extraplexal, and distal, and for recovery of motor and sensory function. Knowledge of and the ability to perform these transfers is paramount to the success of these complex reconstructions.

References

Evidence-based Medicine: Levels of evidence are described in the table of

contents. In this article, references 2, 4, 7, 8, 19, and 22 are level III studies. References 6, 9-18, 20, 21, and 23-48 are level IV studies. References 1, 3, and 5 are level V expert opinion.

References printed in **bold type** are those published in the past 5 years.

- Meals RA, Nelissen RG: The origin and meaning of "neurotization." J Hand Surg Am 1995;20(1):144-146.
- 2. Swanson AN, Wolfe SW, Khazzam M, Feinberg J, Ehteshami J, Doty S: Comparison of neurotization versus nerve repair in an animal model of chronically denervated muscle. *J Hand Surg Am* 2008;33(7):1093-1099.
- Tung TH, Mackinnon SE: Nerve transfers: Indications, techniques, and outcomes. J Hand Surg Am 2010;35(2): 332-341.
- Garg R, Merrell GA, Hillstrom HJ, Wolfe SW: Comparison of nerve transfers and nerve grafting for traumatic upper plexus palsy: A systematic review and analysis. J Bone Joint Surg Am 2011;93(9):819-829.
- Rohde RS, Wolfe SW: Nerve transfers for adult traumatic brachial plexus palsy (brachial plexus nerve transfer). HSS J 2007;3(1):77-82.
- Leechavengvongs S, Ngamlamiat K, Malungpaishrope K, Uerpairotkit C, Witoonchart K, Kulkittiya S: End-to-side radial sensory to median nerve transfer to restore sensation and relieve pain in C5 and C6 nerve root avulsion. J Hand Surg Am 2011;36(2):209-215.
- Isaacs JE, Cheatham S, Gagnon EB, Razavi A, McDowell CL: Reverse endto-side neurotization in a regenerating nerve. J Reconstr Microsurg 2008;24(7): 489-496.
- Kale SS, Glaus SW, Yee A, et al: Reverse end-to-side nerve transfer: From animal model to clinical use. *J Hand Surg Am* 2011;36(10):1631-1639, e2.
- Oberlin C, Béal D, Leechavengvongs S, Salon A, Dauge MC, Sarcy JJ: Nerve transfer to biceps muscle using a part of ulnar nerve for C5-C6 avulsion of the brachial plexus: Anatomical study and report of four cases. J Hand Surg Am 1994;19(2):232-237.
- Ray WZ, Pet MA, Yee A, Mackinnon SE: Double fascicular nerve transfer to the biceps and brachialis muscles after brachial plexus injury: Clinical outcomes in a series of 29 cases. J Neurosurg 2011; 114(6):1520-1528.
- 11. Bhandari PS, Deb P: Fascicular selection for nerve transfers: The role of the nerve stimulator when restoring elbow flexion

in brachial plexus injuries. J Hand Surg Am 2011;36(12):2002-2009.

- Teboul F, Kakkar R, Ameur N, Beaulieu JY, Oberlin C: Transfer of fascicles from the ulnar nerve to the nerve to the biceps in the treatment of upper brachial plexus palsy. J Bone Joint Surg Am 2004;86(7): 1485-1490.
- Leechavengvongs S, Witoonchart K, Uerpairojkit C, Thuvasethakul P, Ketmalasiri W: Nerve transfer to biceps muscle using a part of the ulnar nerve in brachial plexus injury (upper arm type): A report of 32 cases. J Hand Surg Am 1998;23(4):711-716.
- Leechavengvongs S, Witoonchart K, Uerpairojkit C, Thuvasethakul P, Malungpaishrope K: Combined nerve transfers for C5 and C6 brachial plexus avulsion injury. J Hand Surg Am 2006; 31(2):183-189.
- Brandt KE, Mackinnon SE: A technique for maximizing biceps recovery in brachial plexus reconstruction. *J Hand Surg Am* 1993;18(4):726-733.
- Novak CB, Mackinnon SE, Tung TH: Patient outcome following a thoracodorsal to musculocutaneous nerve transfer for reconstruction of elbow flexion. Br J Plast Surg 2002; 55(5):416-419.
- Mackinnon SE, Novak CB, Myckatyn TM, Tung TH: Results of reinnervation of the biceps and brachialis muscles with a double fascicular transfer for elbow flexion. *J Hand Surg Am* 2005;30(5): 978-985.
- Liverneaux PA, Diaz LC, Beaulieu JY, Durand S, Oberlin C: Preliminary results of double nerve transfer to restore elbow flexion in upper type brachial plexus palsies. *Plast Reconstr Surg* 2006;117(3): 915-919.
- Carlsen BT, Kircher MF, Spinner RJ, Bishop AT, Shin AY: Comparison of single versus double nerve transfers for elbow flexion after brachial plexus injury. *Plast Reconstr Surg* 2011;127(1): 269-276.
- Leechavengvongs S, Witoonchart K, Uerpairojkit C, Thuvasethakul P: Nerve transfer to deltoid muscle using the nerve to the long head of the triceps, part II: A report of 7 cases. J Hand Surg Am 2003; 28(4):633-638.
- Bertelli JA, Ghizoni MF: Reconstruction of C5 and C6 brachial plexus avulsion injury by multiple nerve transfers: Spinal accessory to suprascapular, ulnar fascicles to biceps branch, and triceps long or lateral head branch to axillary nerve. *J Hand Surg Am* 2004;29(1):131-139.
- 22. Merrell GA, Barrie KA, Katz DL, Wolfe SW: Results of nerve transfer techniques

for restoration of shoulder and elbow function in the context of a metaanalysis of the English literature. *J Hand Surg Am* 2001;26(2):303-314.

- Raksakulkiat R, Leechavengvongs S, Malungpaishrope K, Uerpairojkit C, Witoonchart K, Chongthammakun S: Restoration of winged scapula in upper arm type brachial plexus injury: Anatomic feasibility. J Med Assoc Thai 2009;92(suppl 6):5244-5250.
- Uerpairojkit C, Leechavengvongs S, Witoonchart K, Malungpaishorpe K, Raksakulkiat R: Nerve transfer to serratus anterior muscle using the thoracodorsal nerve for winged scapula in C5 and C6 brachial plexus root avulsions. J Hand Surg Am 2009;34(1): 74-78.
- Terzis JK, Kostas I: Suprascapular nerve reconstruction in 118 cases of adult posttraumatic brachial plexus. *Plast Reconstr Surg* 2006;117(2):613-629.
- Bertelli JA, Ghizoni MF: Transfer of the accessory nerve to the suprascapular nerve in brachial plexus reconstruction. *J Hand Surg Am* 2007;32(7):989-998.
- Suzuki K, Doi K, Hattori Y, Pagsaligan JM: Long-term results of spinal accessory nerve transfer to the suprascapular nerve in upper-type paralysis of brachial plexus injury. J Reconstr Microsurg 2007;23(6):295-299.
- Hattori Y, Doi K, Sakamoto S, Yukata K: Sensory recovery of the hand with intercostal nerve transfer following complete avulsion of the brachial plexus. *Plast Reconstr Surg* 2009;123(1):276-283.
- 29. Kovachevich R, Kircher MF, Wood CM, Spinner RJ, Bishop AT, Shin AY: Complications of intercostal nerve transfer for brachial plexus reconstruction. J Hand Surg Am 2010; 35(12):1995-2000.
- Giddins GE, Kakkar N, Alltree J, Birch R: The effect of unilateral intercostal nerve transfer upon lung function. *J Hand Surg Br* 1995;20(5):675-676.

- 31. Doi K, Muramatsu K, Hattori Y, et al: Restoration of prehension with the double free muscle technique following complete avulsion of the brachial plexus: Indications and long-term results. J Bone Joint Surg Am 2000;82(5):652-666.
- 32. Xu WD, Lu JZ, Qiu YQ, et al: Hand prehension recovery after brachial plexus avulsion injury by performing a fulllength phrenic nerve transfer via endoscopic thoracic surgery. *J Neurosurg* 2008;108(6):1215-1219.
- Gu YD, Ma MK: Use of the phrenic nerve for brachial plexus reconstruction. *Clin Orthop Relat Res* 1996;323:119-121.
- Hierner R, Berger AK: Did the partial contralateral C7-transfer fulfil our expectations? Results after 5 year experience. Acta Neurochir Suppl 2007; 100:33-35.
- 35. Liu J, Pho RW, Kour AK, Zhang AH, Ong BK: Neurologic deficit and recovery in the donor limb following cross-C7 transfer in brachial-plexus injury. *J Reconstr Microsurg* 1997;13(4):237-243.
- Songcharoen P, Wongtrakul S, Mahaisavariya B, Spinner RJ: Hemicontralateral C7 transfer to median nerve in the treatment of root avulsion brachial plexus injury. J Hand Surg Am 2001;26(6):1058-1064.
- 37. Sammer DM, Kircher MF, Bishop AT, Spinner RJ, Shin AY: Hemi-contralateral C7 transfer in traumatic brachial plexus injuries: Outcomes and complications. *J Bone Joint Surg Am* 2012;94(2):131-137.
- Zheng XY, Hou CL, Gu YD, Shi QL, Guan SB: Repair of brachial plexus lower trunk injury by transferring brachialis muscle branch of musculocutaneous nerve: Anatomic feasibility and clinical trials. *Chin Med J* (*Engl*) 2008;121(2):99-104.
- Novak CB, Mackinnon SE: Distal anterior interosseous nerve transfer to the deep motor branch of the ulnar nerve for reconstruction of high ulnar nerve

injuries. J Reconstr Microsurg 2002; 18(6):459-464.

- Haase SC, Chung KC: Anterior interosseous nerve transfer to the motor branch of the ulnar nerve for high ulnar nerve injuries. *Ann Plast Surg* 2002; 49(3):285-290.
- 41. Bertelli JA, Kechele PR, Santos MA, Besen BA, Duarte H: Anatomical feasibility of transferring supinator motor branches to the posterior interosseous nerve in C7-T1 brachial plexus palsies: Laboratory investigation. J Neurosurg 2009;111(2):326-331.
- 42. Bertelli JA, Ghizoni MF: Transfer of supinator motor branches to the posterior interosseous nerve in C7-T1 brachial plexus palsy. *J Neurosurg* 2010; 113(1):129-132.
- 43. Dong Z, Gu YD, Zhang CG, Zhang L: Clinical use of supinator motor branch transfer to the posterior interosseous nerve in C7-T1 brachial plexus palsies. *J Neurosurg* 2010;113(1):113-117.
- Brown JM, Tung TH, Mackinnon SE: Median to radial nerve transfer to restore wrist and finger extension: Technical nuances. *Neurosurgery* 2010; 66(3 suppl operative):75-83.
- Mackinnon SE, Roque B, Tung TH: Median to radial nerve transfer for treatment of radial nerve palsy: Case report. J Neurosurg 2007;107(3):666-671.
- Ray WZ, Mackinnon SE: Clinical outcomes following median to radial nerve transfers. J Hand Surg Am 2011; 36(2):201-208.
- Bertelli JA, Ghizoni MF: Very distal sensory nerve transfers in high median nerve lesions. *J Hand Surg Am* 2011; 36(3):387-393.
- Ducic I, Dellon AL, Bogue DP: Radial sensory neurotization of the thumb and index finger for prehension after proximal median and ulnar nerve injuries. J Reconstr Microsurg 2006; 22(2):73-78.